

ENTROPION TREATMENT

with **JETT** PLASMA LIFT MEDICAL



REJUVENATES
THE WORLD!



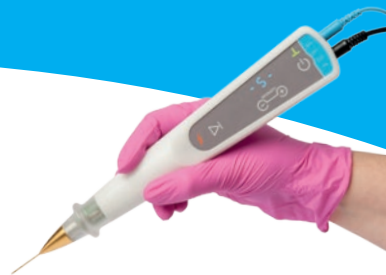

Non-surgical treatment of lower eyelid entropion. Patient (70 y/o woman) was treated according to JETT protocol during 1 session.



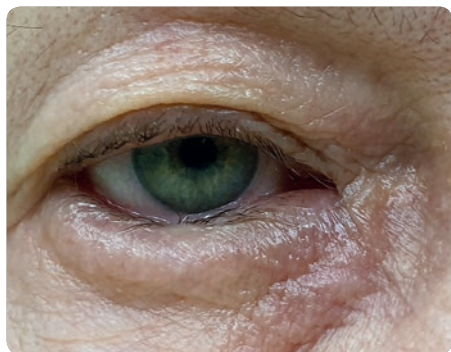

Before



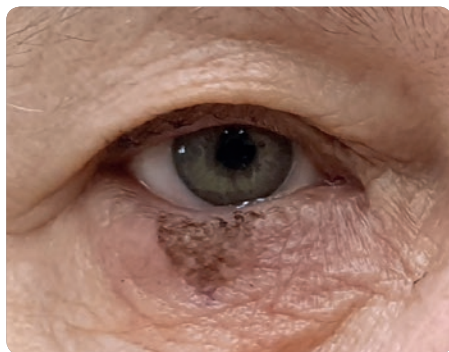

2 days after



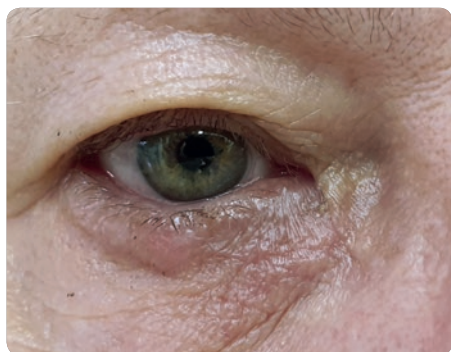

1 month after

Courtesy to MUDr. Marie Petrikovitsova,
Military Hospital Brno, Czech republic

Entro-Ectro 2019/01

ECTROPION TREATMENT

with **JETT** PLASMA LIFT MEDICAL



REJUVENATES
THE WORLD!



Combination treatment of surgery and JETT PLASMA. Woman, 91 y/o, surgery without sufficient effect. Two weeks after operation was JETT PLASMA applied on the inside of the eyelid in place of ectropion for additional skin retraction. Results are more than satisfying.



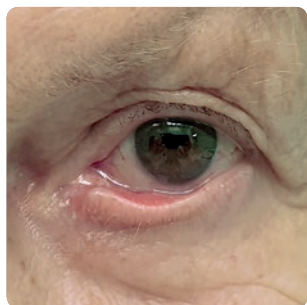

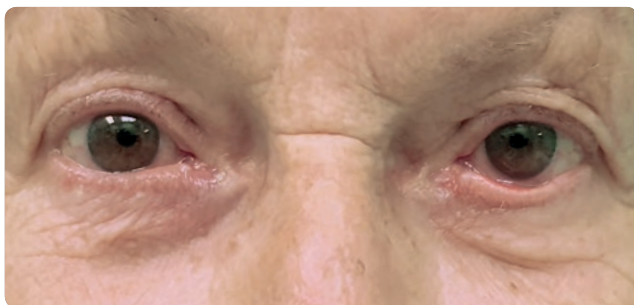

Before



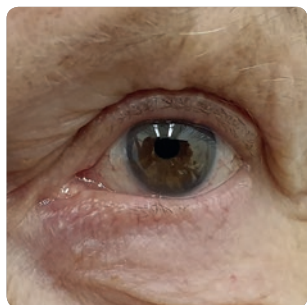

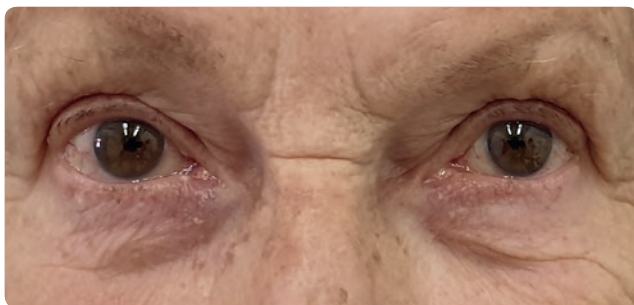

1 month after

Courtesy to MUDr. Marie Petrikovitsova, Military Hospital Brno, Czech republic